Mounier-Kuhn syndrome

Petru Emil Muntean, MD

Department of Pneumonology, Campeni Chronic Diseases Hospital, Campeni City, Alba County, Romania A 65 year old male, nonsmoker was admitted into the Pneumology Department with the complaints of productive cough, dyspnea, chest pain and fatigue. He is a known patient, under treatment for chronic obstructive pulmonary disease. Over the years he had multiple lower respiratory tract infections. Physical examination showed bilateral inspiratory crackles and turgid jugular veins. Purulent sputum was analyzed and Pseudomonas aeruginosa was isolated. Blood analysis came normal. Spirometry test showed forced expiratory volume in the first second 35%, forced vital capacity 44% and tiffeneau index of 79. Arterial blood gases showed hypoxemia and hypercapnia with respiratory acidosis. The patient received nasal oxygen at 1.5 liters/minute, bronchodilators, antibiotics associated with mucolytic treatment and physical rehabilitation therapy¹. Pneumococcal + flu vaccination, regular follow-up visits were suggested. After 14 days, the patient was discharged and has been doing well since.

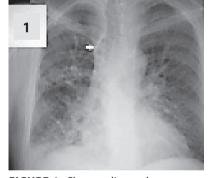

FIGURE 1. Chest radiography posteroanterior view revealed right paratracheal lucency, reticular dense areas and cystic lesions mostly in the right middle and lower zones and ill defined opaque regions.

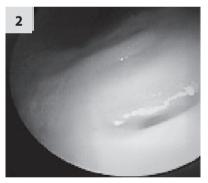

FIGURE 2. Bronchoscopy revealed diverticulum vents on the tracheal wall.

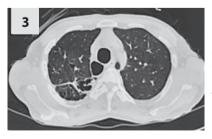

FIGURE 3. Chest computed tomography, axial view revealing bilateral cystic bronchiectasis presenting mainly in the right middle and lower lobe and also dilated trachea (>4 centimeters) and bilateral main stem bronchi diverticula emerging from the intrathoracic trachea.

REFERENCE:

 Woodring JH, Howard RS 2nd, Rehm SR. Congenital tracheobronchomegaly (Mounier-Kuhn syndrome): A report of 10 cases and review of the literature. J Thorac Imaging 1991;6:1-10.

Correspondence:

Petru Emil Muntean Str. 1 Decembrie 1918, P.C. 405100 Campia Turzii, Cluj County, Romania Tel.: +40751476432 E-mail: muntean.petruemil@yahoo.com